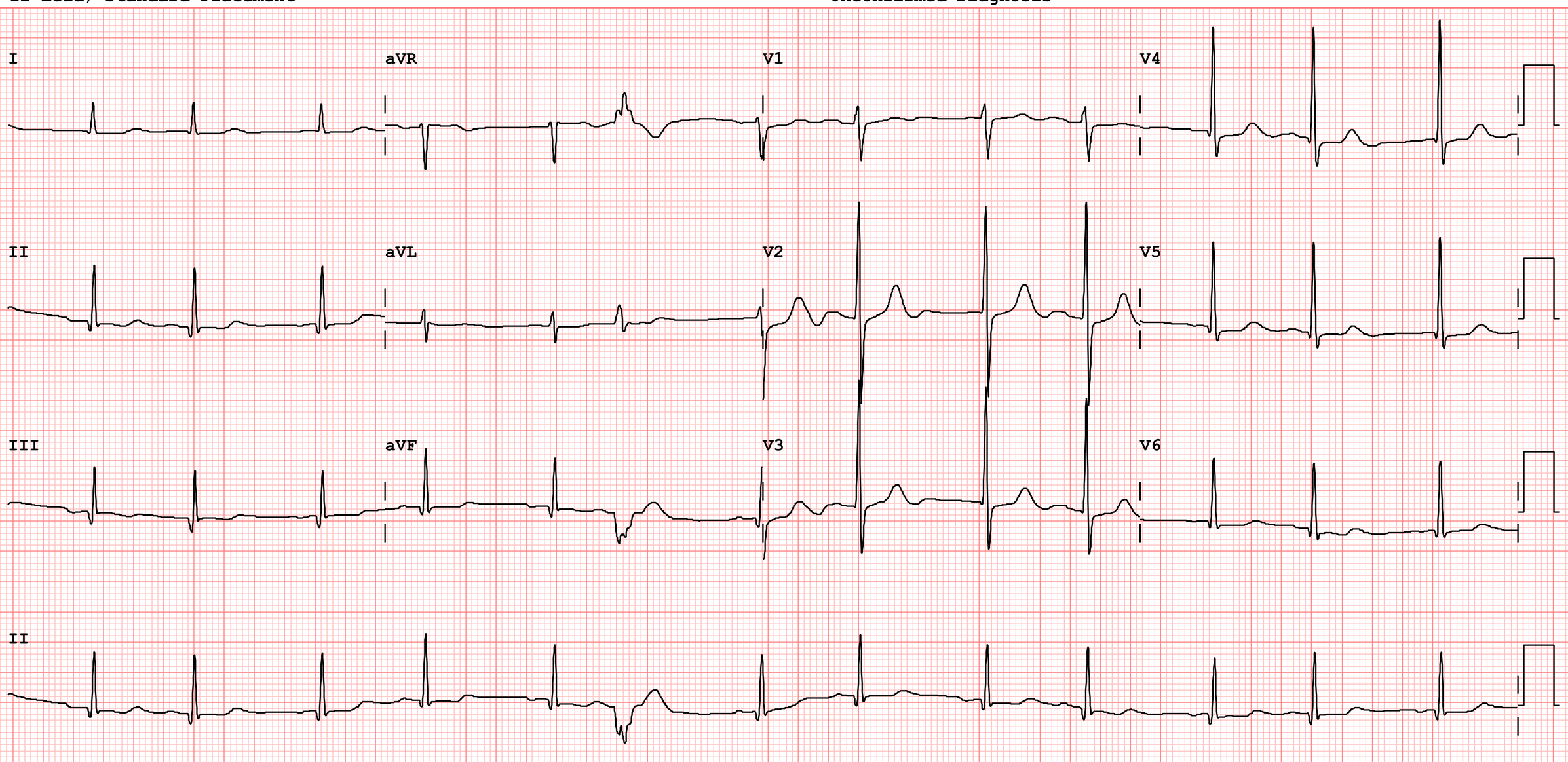
PINGILI VENKATESHWARRAO 06/10/2024 11:26:07

90 Years Male SRINIVASA HEART CENTRE,HNK,WGL.

Rate	84	. SINUS OR ECTOPIC ATRIAL RHYTHM	P axis (-45,135)
RR	714	. MULTIPLE PREMATURE COMPLEXES, VENT & SUPRAVEN	V and SV complexes w/ short R-R
PR	143	. ABNORMAL R-WAVE PROGRESSION, EARLY TRANSITION	QRS area>0 in V2
QRSD	88	. PROBABLE INFERIOR INFARCT, OLD	Q>35mS, II III aVF
QT	407	. BASELINE WANDER IN LEAD(S) V1,V4,V5,V6	
QTcB	482		
QTcF	455		
--AXIS--			
P	-57		
QRS	55		
T	4		

- ABNORMAL ECG -

12 Lead; Standard Placement Unconfirmed Diagnosis



Device: Speed: 25 mm/sec Limb: 10 mm/mV Chest: 10.0 mm/mV F 60~ 0.15-150 Hz 100B CL P?